



Title	Total transferrin in cerebrospinal fluid is a novel biomarker for spontaneous intracranial hypotension
Author(s)	Iijima, Junko; Hoshi, Kyoka; Ito, Hiromi; Kanno, Mayumi; Murakami, Yuta; Takahashi, Koichi; Matsumoto, Kana; Yamaguchi, Yoshiki; Nakajima, Madoka; Miyajima, Masakazu; Arai, Hajime; Kanai, Mitsuyasu; Kitazume, Shinobu; Honda, Takashi; Hashimoto, Yasuhiro
Citation	Fukushima Journal of Medical Science. 67(2): 64-70
Issue Date	2021
URL	http://ir.fmu.ac.jp/dspace/handle/123456789/1586
Rights	© 2021 The Fukushima Society of Medical Science. This article is licensed under a Creative Commons [Attribution-NonCommercial-ShareAlike 4.0 International] license.
DOI	10.5387/fms.2020-19
Text Version	publisher



Total transferrin in cerebrospinal fluid is a novel biomarker for spontaneous intracranial hypotension

Junko Iijima^{1)*}, Kyoka Hoshi^{1)*}, Hiromi Ito^{1)*}, Mayumi Kanno¹⁾, Yuta Murakami²⁾, Koichi Takahashi³⁾, Kana Matsumoto⁴⁾, Yoshiki Yamaguchi⁴⁾, Madoka Nakajima⁵⁾, Masakazu Miyajima⁵⁾, Hajime Arai⁵⁾, Mitsuyasu Kanai⁶⁾, Shinobu Kitazume⁷⁾, Takashi Honda⁸⁾ and Yasuhiro Hashimoto¹⁾

Departments of ¹⁾Biochemistry, ²⁾Neurosurgery, ⁷⁾Preparing Section for the School of Health Sciences, and ⁸⁾Human Life Sciences, Fukushima Medical University, 1 Hikarigaoka, Fukushima City, Fukushima 960-1295, Japan, ³⁾Department of Neurosurgery, Sanno Hospital, 8-10-16 Akasaka, Minato-ku, Tokyo 107-0052, Japan, ⁴⁾Structural Glycobiology Team, Systems Glycobiology Research Group, RIKEN Global Research Cluster, 2-1 Hirosawa, Wako City, Saitama 351-0198, Japan, ⁵⁾Department of Neurosurgery, Juntendo University, 2-1-1 Hongo, Bunkyo-ku, Tokyo 113-8421, Japan, ⁶⁾Division of Neurology, Mihara Memorial Hospital, Isezaki City, Gunma 372-0006, Japan

(Received August 31, 2020, accepted June 15, 2021)

Abstract

Spontaneous intracranial hypotension (SIH) is caused by cerebrospinal fluid (CSF) leakage. Patients with SIH experience postural headaches, nausea, *etc.*, due to CSF hypovolemia. Imaging studies and clinical examinations, such as radioisotope (RI) scintigraphy, are useful for diagnosing SIH. However, 20-30% of patients do not show typical morphology and clinical test results. We previously reported that CSF contains transferrin (Tf) isoforms: “brain-type” Tf derived from the choroid plexus and “serum-type” Tf derived from blood. We showed that both isoforms increased in the CSF of patients with SIH by Western blotting. In the present study, we demonstrate that conventional ELISA for quantifying total Tf is useful for diagnosing SIH more accurately than Western blotting. In addition, SIH with chronic subdural hematoma (CSDH) was also accurately diagnosed. Total Tf in the CSF can serve as a useful biomarker for diagnosing SIH with or without CSDH.

Key words : chronic subdural hematoma (CSDH), enzyme-linked immunosorbent assay (ELISA), spontaneous intracranial hypotension (SIH), transferrin (Tf)

Introduction

Cerebrospinal fluid (CSF) physically cushions the brain and the spinal cord. Normally, CSF circulates and is constantly replenished. CSF is produced by the choroid plexus and secreted into the

ventricles of the brain. The constant secretion of CSF contributes to vital functions such as providing nourishment, waste removal, and protection to the brain.

Spontaneous intracranial hypotension (SIH) is caused by CSF leak, and the resulting CSF hypovo-

*These authors equally contributed to the present study.

Corresponding author : Yasuhiro Hashimoto Email : yasuc@fmu.ac.jp

Present affiliations and addresses :

Mayumi Kanno, Takashi Honda, Yasuhiro Hashimoto : Department of Forensic Medicine, Fukushima Medical University School of Medicine, 1 Hikarigaoka, Fukushima City, Fukushima 960-1295, Japan

Yoshiki Yamaguchi : Laboratory of Pharmaceutical Physical Chemistry, Tohoku Medical and Pharmaceutical University, 4-4-1 Komatsushima, Aoba-ku, Sendai City, Miyagi 981-8558, Japan

©2021 The Fukushima Society of Medical Science. This article is licensed under a Creative Commons [Attribution-NonCommercial-ShareAlike 4.0 International] license.

<https://creativecommons.org/licenses/by-nc-sa/4.0/>

lemia leads to orthostatic headaches. Clinical evaluation shows low intracranial pressure (ICP) and diffuse pachymeningeal enhancement on magnetic resonance imaging (MRI)¹⁻⁴. Brain MRI and radioisotope (RI) cisternography can be used to identify SIH. Although these clinical tests are useful, 20–30% of patients with SIH do not show the typical manifestations³. New tests and biomarkers are required for accurate diagnosis and timely intervention.

Transferrin (Tf) is an iron-binding protein secreted from the liver that carries iron to other organs via the blood stream^{5,6}. In previous studies, we identified two isoforms of Tf, with different glycosylation patterns, in the CSF. One isoform was designated as “serum-type” Tf, or Tf-2, which has glycans like those of serum transferrin, suggesting that the isoform is derived from blood. The other isoform, designated as “brain-type” Tf, or Tf-1, was detected in the CSF but not in serum⁷⁻⁹. Brain-type Tf was undetectable in the CSF of patients with hydranencephaly, lacking cerebral hemispheres, suggesting that brain-type Tf is of hemispheric origin¹⁰. We found that both isoforms were increased in the CSF of patients with SIH¹¹, suggesting that Tf isoforms could be a new diagnostic marker for SIH.

Although each isoform was quantified by Western blotting, this method is time- and labor-consuming. In contrast, conventional ELISA is fast, sensitive, reproducible, and operationally high-throughput, but it does not distinguish Tf isoforms. This study aimed to demonstrate the usefulness of “total” Tf quantified by conventional ELISA in diagnosing SIH.

Materials and methods

Patients

We consecutively recruited patients suspected of SIH by lumbar puncture at the Sanno Hospital, as previously described¹¹. In brief, patients were diagnosed by clinical presentation, particularly orthostatic headache, MRI and/or computed tomography (CT), and RI scintigraphy. The diagnosis of SIH was based on the International Classification of Headache Disorders, 3rd edition (beta version)¹² and the diagnostic criteria reported by Schievink *et al.*¹³ as follows: (1) Morphological evidence of CSF leakage such as pachymeningeal enhancement on cranial MRI (Fig. 1) and/or low CSF opening pressure (≤ 60 mm H₂O). (2) No recent history of dural puncture. (3) Not attributable to another disorder. Non-SIH patients were defined as those suspected of SIH based on clinical presentation, but not fulfilling any of the above criteria. This study was approved by the Ethics Committees of Sanno Hospital (Approval No. 14-S-17 and 14-S-18) and Fukushima Medical University (Approval No. 2466), which are guided by local policy, national law, and the World Medical Association Declaration of Helsinki.

CSF

CSF samples from 150 patients were analyzed. Tf isoforms, rather than total Tf, were analyzed in 58 of 150 patients by Western blot in our previous study; these data were included in the present study, along with 92 new Western blot cases, all 150

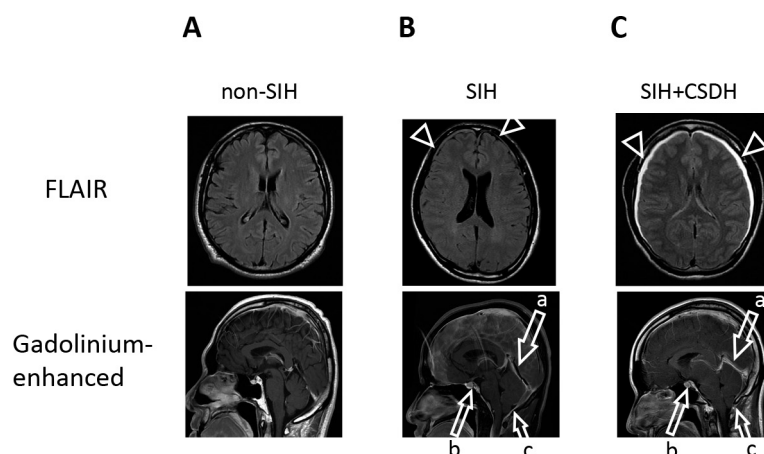

Fig 1. Cranial magnetic resonance imaging of patients without spontaneous intracranial hypotension (non-SIH), SIH, and SIH with chronic subdural hematoma (SIH+CSDH).

MRI image of a non-SIH patient (A). Diffuse pachymeningeal gadolinium enhancement (arrowhead in the upper panel) and enlarged pituitary, cerebellar tonsil descent, and intracranial venous dilatation (arrows a, b, c respectively, in the lower panel) is shown with an SIH patient (B). In addition to these findings, a patient with SIH+CSDH patient has subdural hematoma (arrowhead in the upper panel) (C).

of which were also investigated with conventional ELISA. Patients were categorized into non-SIH, SIH, or SIH with CSDH (SIH+CSDH) groups. In the non-SIH group, there were 35 subjects (16 males and 19 females) with a mean age of 36.9 ± 18.4 years (range, 9–72 years). SIH (SIH without CSDH) was diagnosed in 57 cases (20 males and 37 females), mean age 39.4 ± 9.0 years (range, 26–64 years). SIH+CSDH was diagnosed in 58 cases (36 males and 22 females), mean age 48.9 ± 11.3 years (range, 20–77 years). CSF samples were withdrawn after the measurement of ICP, and were centrifuged to remove cells and debris. What remained was stored in polypropylene tubes at -80°C until analysis.

Conventional ELISA

Total concentration of Tf was measured in CSF as follows. A 96-well plate was coated with anti-Tf polyclonal antibody (Bethyl laboratories, 1 : 1,000) at 4°C overnight, and blocked with 0.5% bovine serum albumin (BSA) for 2 h at room temperature. Each CSF sample (1 : 6,000–70,000 dilution) was added and incubated for 2 h at 20°C , and then incubated with a horseradish peroxidase (HRP)-conjugated goat antihuman Tf antibody (Bethyl laboratories, 1 : 20,000) for 2 h at 20°C . The signal was detected with a TMB Microwell Peroxidase Substrate System (KPL, 50-76-11) and quantified by Plate CHAMELEON (Hidex), with apo-Transferrin (Sigma, T4382) used as a standard.

Western blotting

We quantified Tf isoforms, brain-type and serum-type (formerly Tf-1 and Tf-2, respectively) by immunoblotting as previously described¹¹⁾. Briefly, each CSF sample was dissolved in sample buffer and boiled for 5 min. The CSF sample was loaded onto 7.5% SDS-polyacrylamide gels (SuperSep™ Ace; Wako Pure Chemical Industries, Osaka, Japan) and transferred to nitrocellulose membranes. After blocking the membrane with 3% skim milk in phosphate-buffered saline with Tween (PBST), and incubating sequentially with an anti-Tf antibody (Bethyl Laboratories) and an HRP-labeled anti-goat IgG (Jackson ImmunoResearch Laboratories, West Grove, PA), the protein was detected using a SuperSignal West Dura Chemiluminescence Substrate Kit (Pierce Biotechnology, Rockford, IL). Signal intensities were quantified by chromato-scanning with a CS Analyzer 2.0 (ATTO, Tokyo, Japan).

Measurement of ICP and RI residual activity

ICP and RI residual activity in the CSF was calculated as previously described¹¹⁾.

Statistical analyses

Statistical analyses for non-SIH, SIH and SIH+CSDH were determined to be non-parametric by the Kruskal-Wallis test. We checked for correlations between total Tf and the two Tf isoforms or two clinical tests, and ICP and RI residual activity, using Spearman's rank correlation coefficient. Statistical analyses were performed using SPSS Statistics software (IBM Japan).

Results

MRI of non-SIH, SIH, and SIH+CSDH patients

Medical imaging is valuable for the diagnosis of CSF leakage. SIH has some characteristic imaging features¹⁴⁾. In Fig. 1, cranial MRI reveals that diffuse pachymeningeal gadolinium enhancement is observed in SIH (Fig. 1B, in the upper panel), and that typical signs of intracranial hypotension are also observable; *i.e.*, intracranial venous dilatation, enlarged pituitary, and cerebellar tonsil descent (a, b, and c, respectively, in the lower panels of Fig. 1B and C). In addition, subdural hematoma was observed in a patient with SIH+CSDH (Fig. 1C, upper panel). Conversely, one non-SIH patient did not show morphological changes (Fig. 1A).

Increase of Tf levels in the CSF of patients with SIH and SIH+CSDH.

We analyzed Tf isoforms in the CSF by Western blotting: brain-type Tf (Tf-1) derived from the choroid plexus and serum-type Tf (Tf-2) from blood. We previously reported that the levels of brain-type Tf and serum-type Tf were elevated in SIH. In patients with non-SIH, SIH, and SIH+CSDH, brain-type Tf levels (mean \pm S.D.) were 7.7 ± 3.5 ng/ μL , 14.7 ± 7.1 ng/ μL , and 14.5 ± 6.6 ng/ μL , respectively, whereas those of serum-type Tf were 18.9 ± 6.0 ng/ μL , 38.4 ± 36.4 ng/ μL , and 38.0 ± 22.6 ng/ μL , respectively. Subsequently, we investigated total Tf concentration in the CSF by conventional ELISA. As shown in Fig. 2, total Tf levels were higher in patients with SIH and SIH+CSDH than in those with non-SIH. The total Tf levels were 16.4 ± 7.2 ng/ μL in the non-SIH group, 42.1 ± 33.6 ng/ μL in the SIH group, and 42.0 ± 28.4 ng/ μL in the SIH+CSDH group (Fig. 2), indicating that conventional

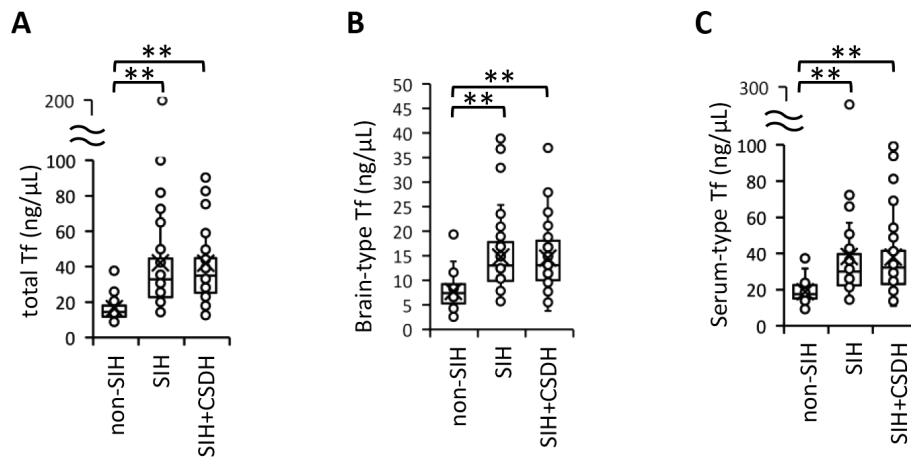

Fig 2. The levels of transferrin (Tf) in cerebrospinal fluid (CSF) are increased in patients with spontaneous intracranial hypotension (SIH) and SIH with chronic subdural hematoma (SIH+CSDH).

Tf concentration was measured in the CSF of non-SIH ($n = 35$), SIH ($n = 57$) and SIH+CSDH ($n = 58$) patients. Total Tf is by conventional ELISA (A). Brain- and serum-type Tf is detected by Western Blotting (B, C). ** $p < 0.01$

ELISA differentiates non-SIH from SIH and SIH+CSDH. No significant differences emerged in Tf concentrations of patients with SIH versus SIH+CSDH using the conventional ELISA or Western blotting.

Superiority of conventional ELISA over Western blotting as a diagnostic tool for SIH and SIH+CSDH.

Data obtained by conventional ELISA and Western blotting were statistically analyzed and compared for their diagnostic accuracy. We established the validity of conventional ELISA as a diagnostic tool for SIH and SIH+CSDH by quantifying its sensitivity and specificity as a clinical test. In SIH, the sensitivity and specificity based on conventional ELISA data were 86.0% and 77.1%, respectively. Western blotting data showed sensitivities and specificities in the range of 78.9–84.2% and 74.3–77.1%, respectively (Table 1), indicating that conventional ELISA is more accurate than Western blotting. The diagnostic accuracy was also high for SIH +

CSDH. The combined data of all patients with SIH (SIH and SIH+CSDH) indicates a sensitivity and specificity of 87.0% and 77.1% in conventional ELISA, versus 80.0–83.5% and 74.3–77.1% in Western blotting, respectively. Conventional ELISA showed high sensitivity and specificity in addition to being faster and having high throughput and reproducibility. These results show the superiority of conventional ELISA over Western blotting as a diagnostic tool for SIH and SIH+CSDH.

Correlation between the levels of total Tf and brain-type Tf or serum-type Tf

The correlation coefficient of total Tf was examined with the Tf isoforms. Data of SIH and SIH+CSDH were combined for the analysis (all SIH patients) (Fig. 3). In non-SIH, total Tf correlated well with Tf isoforms; $r = 0.697$ for brain-type Tf, $r = 0.778$ for serum-type Tf, $r = 0.776$ for brain-type Tf + serum-type Tf (Fig. 3). The correlation coefficient of SIH and SIH+CSDH (all patients with

Table 1. Sensitivity and specificity analysis.

		SIH		SIH+CSDH		all SIH patients	
		SN (%)	SP (%)	SN (%)	SP (%)	SN (%)	SP (%)
ELISA	Total Tf	86.0	77.1	82.8	85.7	87.0	77.1
WB	Brain-type Tf	78.9	77.1	81.0	80.0	82.6	74.3
	Serum-type Tf	84.2	74.3	82.8	74.3	83.5	74.3
	Brain-type + Serum-type Tf	80.7	77.1	79.3	77.1	80.0	77.1

SN : sensitivity, SP : specificity, all SIH patients : Combined data of SIH and SIH+CSDH

SIH : spontaneous intracranial hypotension

SIH+CSDH : spontaneous intracranial hypotension with chronic subdural hematoma

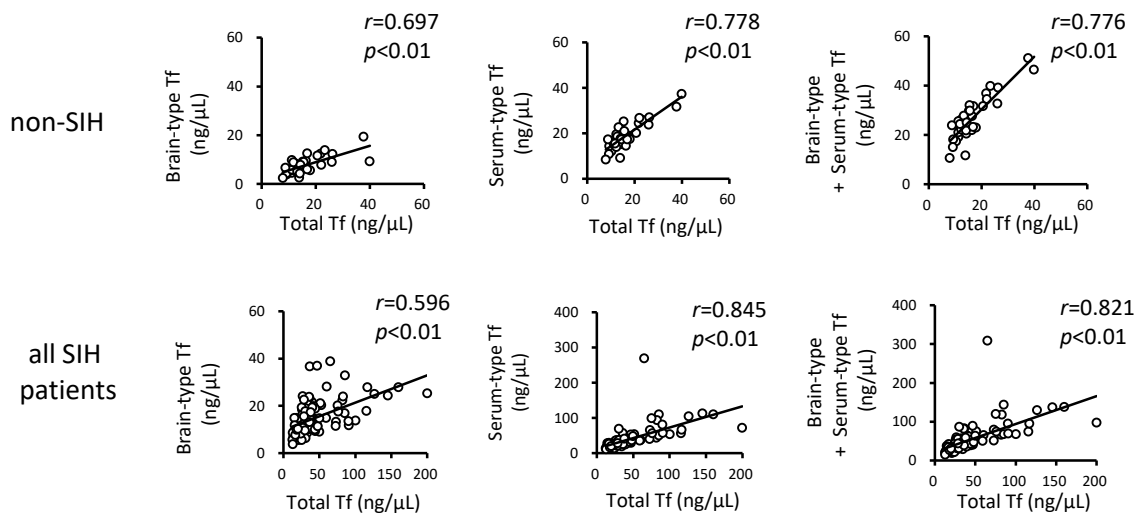

Fig 3. Correlation coefficient analysis on total transferrin (Tf) and Tf isoform levels.

Data obtained by conventional ELISA and Western blotting were subjected to correlation coefficient analysis. The cohort was divided into controls without spontaneous intracranial hypotension (non-SIH) and all SIH patients, which included SIH only and SIH with chronic subdural hematoma (SIH+CSDH). Total Tf was measured by conventional ELISA. Brain and serum-type Tf were quantified by Western blotting.

SIH) was 0.596–0.845, and was similar to that of non-SIH.

Correlation between total Tf and quantitative clinical tests for SIH.

Measurements of ICP and RI residual activity have been established as diagnostic tools for differentiating SIH from non-SIH^{15,16}. These clinical tests were examined for their correlations with total Tf concentration in the CSF. Fig. 4 illustrates that a decrease in ICP is inversely correlated with an increase in total Tf in all SIH patient groups (combined data of SIH and SIH+CSDH) ($r = -0.429$, $p < 0.01$) (Fig. 4, left panel). In addition, a decrease of RI residual activity is inversely correlated with an increase in Tf concentration in the CSF of these patients ($r = -0.414$, $p < 0.01$) (Fig. 4, right panel). In the SIH group, the cutoff of ICP was set at 9.7 mm H₂O and the cutoff of RI residual activity at 24 h after RI injection was set at 20%. The cutoff of total Tf in all SIH groups was set at 17.96 ng/μL. When the ICP cutoff is set at 9.7 mm H₂O, all SIH patients is distinguished from non-SIH with 79.4% sensitivity and 65.1% specificity. When the cutoff of RI residual activity is set at 20%, all SIH patients were differentiated from non-SIH with 64.7% sensitivity and 91.3% specificity. As shown in Table 1, total Tf shows 87.0% sensitivity and 77.1% specificity for the differentiation, indicating that total Tf is a supportive biomarker for diagnosing SIH including SIH+CSDH.

Discussion

The diagnosis of SIH is based on a combination of clinical features and imaging methods^{12,13}. SIH is characterized by low CSF pressure and orthostatic headaches caused by CSF leakage but orthostatic headache is a non-specific complaint with variable manifestations. Medical imaging is valuable for the diagnosis of CSF leakage; e.g., cranial MRI reveals that SIH has characteristic anatomic features (Fig. 1).

In previous studies, we identified two isoforms of Tf, brain-type Tf and serum-type Tf, on Western blot (WB). Both isoforms were elevated in the CSF of patients with SIH¹¹. This prompted us to investigate other laboratory methods to measure Tf in CSF, because WB is not suitable for routine clinical use due to time- and labor-consuming features. Our WB protocol takes 3 days, with a batch limit of 20 specimens. In addition, purified brain-type and serum-type standards are required for quantification. In contrast, conventional ELISA is widely available on commercial platforms, and the assay can be completed within a day. Clinical laboratory staff are usually familiar with ELISA. This facilitates its clinical utility for measuring Tf to diagnose SIH.

In Fig. 2, Western blotting and conventional ELISA showed that total Tf levels are elevated in SIH+CSDH in addition to SIH, suggesting that total Tf could be a new diagnostic marker for SIH.

Although Tf isoforms are not distinguishable via conventional ELISA, this method is clinically

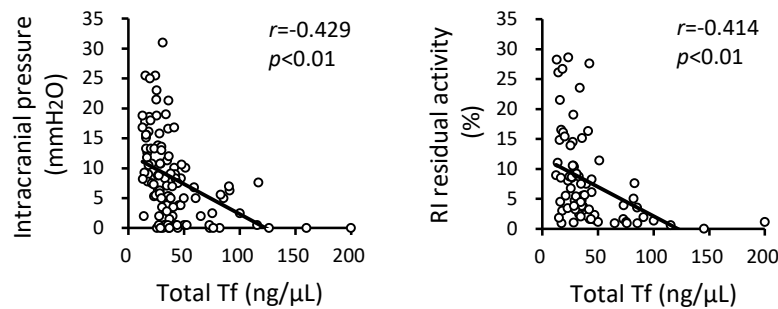

Fig 4. Correlation between CSF total transferrin (Tf) and clinical tests such as intracranial pressure (ICP) and radioisotope (RI) residual activity.

Decrease of ICP and RI residual activity were inversely correlated with increases of total Tf. Patients include those with spontaneous intracranial hypotension (SIH) and SIH with chronic subdural hematoma (SIH+CSDH) (all SIH patients). Total Tf was measured by conventional ELISA.

valuable due to its speed, sensitivity, throughput, and reproducibility. A receiver operating characteristic (ROC) curve shows the relationship between clinical sensitivity and specificity; sensitivity indicates the ability to correctly generate a positive test result for persons who have the disease (true positive); specificity shows the ability to correctly generate a negative test result for persons who do not have the disease (true negative). From sensitivity and specificity analyses, conventional ELISA shows better accuracy than Western blotting for diagnosing SIH and SIH+CSDH (Table 1). Next, we examine correlations between the levels of brain-type Tf and serum-type Tf, individually and combined (Fig. 3). The correlation coefficient of all patients with SIH is smaller than that of non-SIH. In particular, brain-type Tf do not show high correlation ($r = 0.523$), suggesting that the levels of brain-type Tf are differentially controlled under CSF leakage. The correlation coefficient of total Tf is similar to that of serum-type Tf in non-SIH and all patients with SIH, possibly because total Tf was mainly composed of serum-type Tf (70~80%).

SIH is caused by CSF leakage from the subarachnoid space. The loss of CSF decreases ICP. CSF leakage can be estimated by RI cisternography. RI injected into the subarachnoid space rapidly decreases due to CSF leakage, resulting in low RI residual activity. Since RI cisternography and ICP measure have been established as diagnostic tools for differentiating SIH from non-SIH^{15,16)}, we examine correlations between total Tf and the clinical tests for SIH (Fig. 4). A decrease in ICP or RI residual activity was inversely correlated with an increase of total Tf in all SIH patient groups. Furthermore, conventional ELISA for measuring total Tf yielded better ROC curves for the differential diagnosis than clinical tests. These results indicate

the use of total Tf measured by conventional ELISA is a biomarker for diagnosing SIH including SIH+CSDH. Conventional ELISA is an excellent system that can measure many samples simultaneously with few errors. It is expected that this system will contribute not only to the diagnosis of SIH, but also, to the assessment of other brain diseases in the future.

We showed that two isoforms of Tf increase in the CSF of patients with SIH, and that total Tf can serve as a biomarker for SIH with and without CSDH. Beyond the immediate utility of transferrin as a biomarker for SIH, our results indicate that iron-related conditions such as anemia and chronic infection should be further investigated in the context of patients with SIH and other neurological conditions.

Acknowledgments

This work was supported in part by the Japan Agency for Medical Research and Development (AMED) [grant numbers 16hm0102042h0001 and 17hm0102042h0002 and 18hm0102042h0003]; the Japan Science and Technology Agency [grant numbers AS221Z00232F, AS231Z01053, 241FT0255, ad 149]; the Ministry of Education, Culture, Sports, Science, and Technology of Japan [a Grant-in-Aid for Scientific Research on Innovative Areas, grant number 23110002 (Deciphering sugar chain-based signals regulating integrative neuronal functions), and a Grant-in-Aid for Scientific Research, grant number 23590367]; The General Insurance Association of Japan [a medical grant research on traffic accidents]; and the National Mutual Insurance Federation of Agricultural Cooperatives.

Conflict of interest disclosure

The authors declare no conflict of interest relevant to this study or the findings outlined in this paper.

Reference

1. Mokri B, Posner JB. Spontaneous intracranial hypotension : the broadening clinical and imaging spectrum of CSF leaks. *Neurology*, **55** : 1771-1772, 2000.
2. Mokri B. Spontaneous intracranial hypotension. *Curr Pain Headache Rep*, **5** : 284-291, 2001.
3. Schievink WI. Spontaneous spinal cerebrospinal fluid leaks and intracranial hypotension. *Jama*, **295** : 2286-2296, 2006.
4. Mokri B. Spontaneous Intracranial Hypotension. *Continuum (Minneap Minn)*, **21** : 1086-1108, 2015.
5. Crichton RR, Charleatoux-Wauters M. Iron transport and storage. *Eur J Biochem*, **164** : 485-506, 1987.
6. Hentze MW, Muckenthaler MU, Galy B, Camaschella C. Two to tango : regulation of Mammalian iron metabolism. *Cell*, **142** : 24-38, 2010.
7. Futakawa S, Nara K, Miyajima M, *et al.* A unique N-glycan on human transferrin in CSF : a possible biomarker for iNPH. *Neurobiol Aging*, **33** : 1807-1815, 2012.
8. Hoshi K, Matsumoto Y, Ito H, *et al.* A unique glycan-isoform of transferrin in cerebrospinal fluid : A potential diagnostic marker for neurological diseases. *Biochim Biophys Acta Gen Subj*, **1861** : 2473-2478, 2017.
9. Nagae M, Morita-Matsumoto K, Arai S, *et al.* Structural change of N-glycan exposes hydrophobic surface of human transferrin. *Glycobiology*, **24** : 693-702, 2014.
10. Murakami Y, Saito K, Ito H, Hashimoto Y. Transferrin isoforms in cerebrospinal fluid and their relation to neurological diseases. *Proc Jpn Acad Ser B Phys Biol Sci*, **95** : 198-210, 2019.
11. Murakami Y, Takahashi K, Hoshi K, *et al.* Spontaneous intracranial hypotension is diagnosed by a combination of lipocalin-type prostaglandin D synthase and brain-type transferrin in cerebrospinal fluid. *Biochim Biophys Acta Gen Subj*, **1862** : 1835-1842, 2018.
12. The International Classification of Headache Disorders, 3rd edition (beta version). *Cephalalgia*, **33** : 629-808, 2013.
13. Schievink WI, Dodick DW, Mokri B, Silberstein S, Bousser MG, Goadsby PJ. Diagnostic criteria for headache due to spontaneous intracranial hypotension : a perspective. *Headache*, **51** : 1442-1444, 2011.
14. Lin JP, Zhang SD, He FF, Liu MJ, Ma XX. The status of diagnosis and treatment to intracranial hypotension, including SIH. *J Headache Pain*, **18** : 4, 2017.
15. Schievink WI, Maya MM, Louy C, Moser FG, Tourje J. Diagnostic criteria for spontaneous spinal CSF leaks and intracranial hypotension. *AJNR Am J Neuroradiol*, **29** : 853-856, 2008.
16. Monteith TS, Kralik SF, Dillon WP, Hawkins RA, Goadsby PJ. The utility of radioisotope cisternography in low CSF/volume syndromes compared to myelography. *Cephalalgia*, **36** : 1291-1295, 2016.